FIG. 1



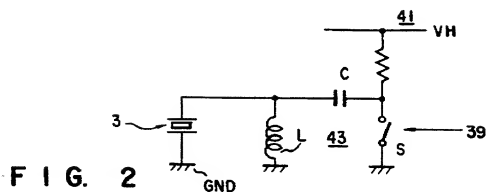

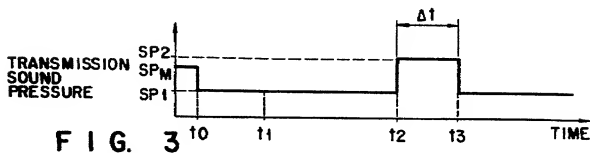

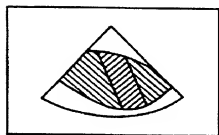

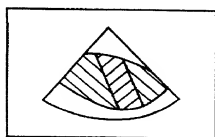

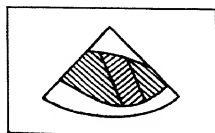

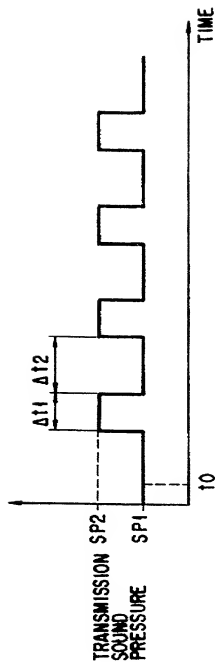

FIG. 5

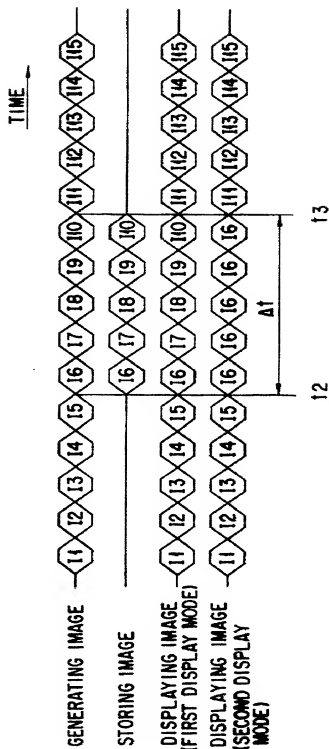

FIG. 6

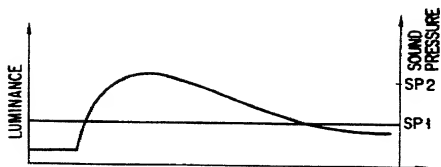

FIG. 7A

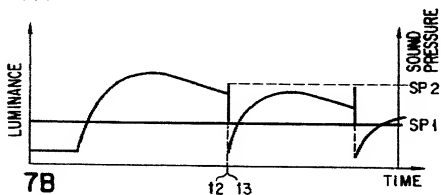

FIG. 7B

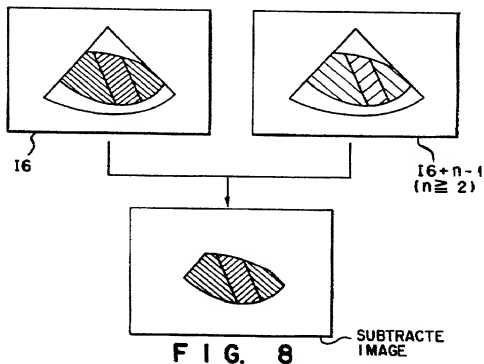

FIG. 8

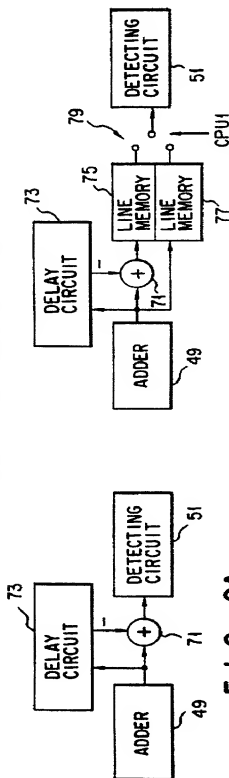

FIG. 9B

FIG. 9A

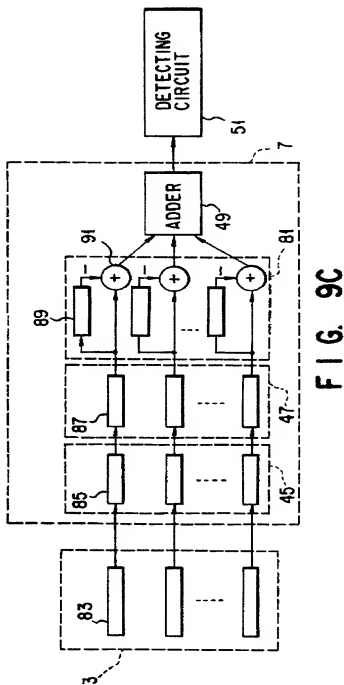

FIG. 9C

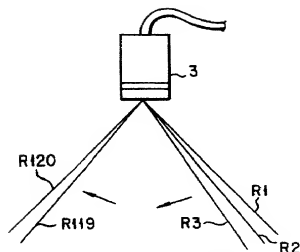

FIG. 10A

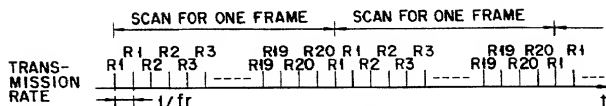

FIG. 10B

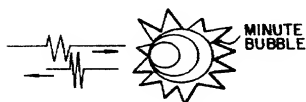

FIG. 10C

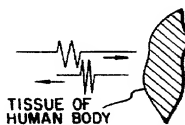

FIG. 10D



FIG. 10E

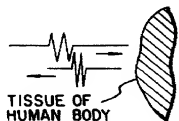

FIG. 10F

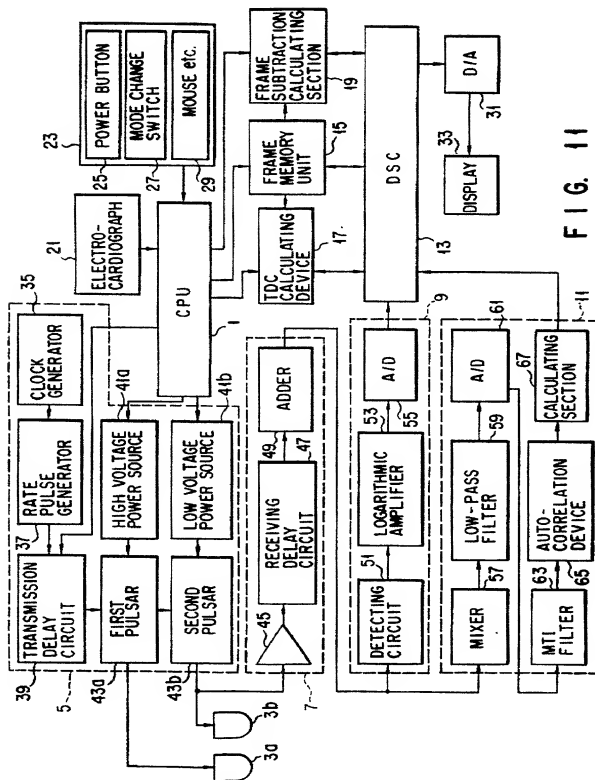

FIG. 11

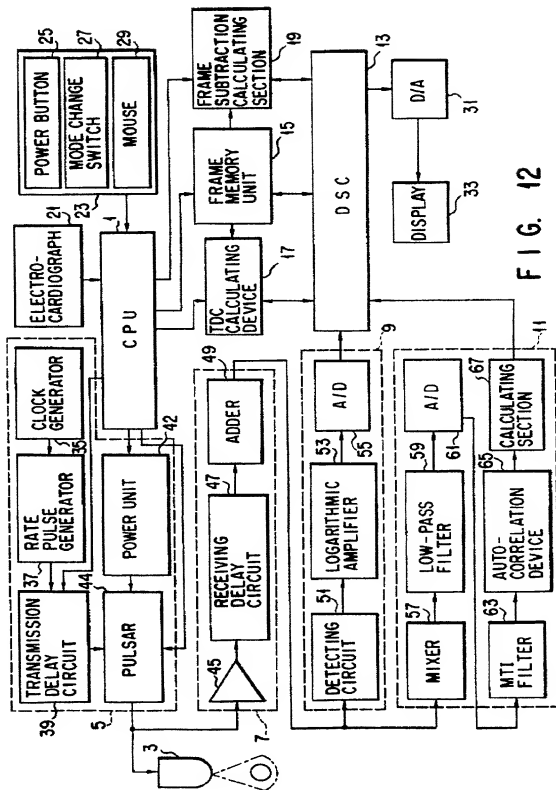

FIG. 12



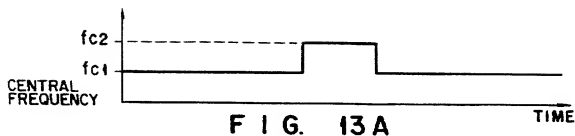

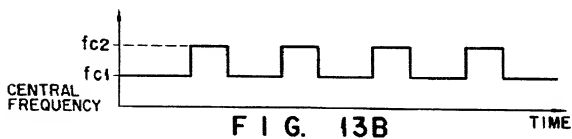

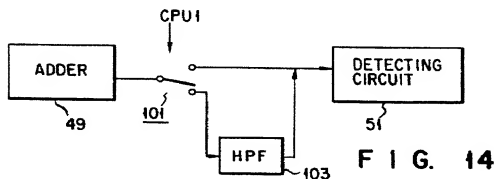

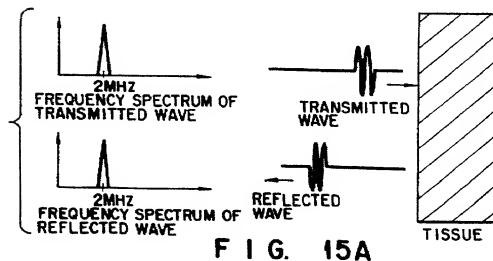

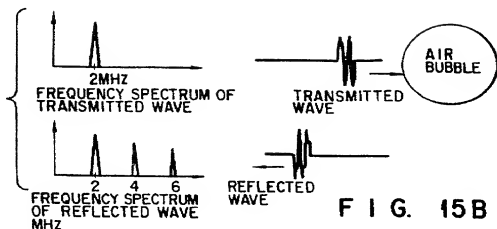

FIG. 15B

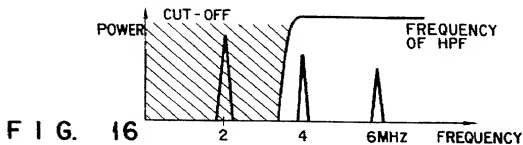

FIG. 16

TISSUE OF CARDIAC MUSCLE
(ECHO SIGNAL IS HIGH)

DIFFICULT TO CONFIRM RISE
OF LUMINANCE AFTER ADDING
SHADOWING AGENT

FIG. 17A



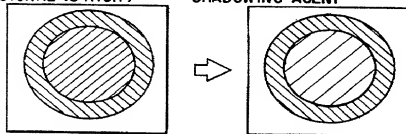

HARMONIC COMPONENT OF
TISSUE OF CARDIAC
MUSCLE IS SMALL

RISE OF LUMINANCE DUE
TO SHADOWING AGENT
CAN BE CONFIRMED

FIG. 17B

